

Journal of the Hellenic Veterinary Medical Society

Vol 66, No 3 (2015)



Sialocele in the cat. A report of 2 cases

V. TSIOLI (Β. ΤΣΙΩΛΗ), G. BRELOU (Γ. ΜΠΡΕΛΛΟΥ), C. SIZIOPKOU (Χ. ΣΙΖΙΟΠΚΟΥ), M. VAMVAKEROU (Μ. ΒΑΜΒΑΚΕΡΟΥ), V. GEORGAKI (Β. ΓΕΩΡΓΑΚΗ), A. VOUTSINOU (Α. ΒΟΥΤΣΙΝΟΥ), C. MASTORA (Χ. ΜΑΣΤΟΡΑ), L. G. PAPAZOGLU (Λ.Γ. ΠΑΠΑΖΟΓΛΟΥ)

doi: [10.12681/jhvms.15857](https://doi.org/10.12681/jhvms.15857)

Copyright © 2018, V TSIOLI, G BRELOU, C SIZIOPKOU, M VAMVAKEROU, V GEORGAKI, A VOUTSINOU, C MASTORA, LG PAPAZOGLU



This work is licensed under a [Creative Commons Attribution-NonCommercial 4.0](https://creativecommons.org/licenses/by-nc/4.0/).

To cite this article:

TSIOLI (Β. ΤΣΙΩΛΗ) V., BRELOU (Γ. ΜΠΡΕΛΛΟΥ) G., SIZIOPKOU (Χ. ΣΙΖΙΟΠΚΟΥ) C., VAMVAKEROU (Μ. ΒΑΜΒΑΚΕΡΟΥ) M., GEORGAKI (Β. ΓΕΩΡΓΑΚΗ) V., VOUTSINOU (Α. ΒΟΥΤΣΙΝΟΥ) A., MASTORA (Χ. ΜΑΣΤΟΡΑ) C., & PAPAZOGLU (Λ.Γ. ΠΑΠΑΖΟΓΛΟΥ) L. G. (2018). Sialocele in the cat. A report of 2 cases. *Journal of the Hellenic Veterinary Medical Society*, 66(3), 141–146. <https://doi.org/10.12681/jhvms.15857>

Sialocele in the cat. A report of 2 cases

**Tsioli V.¹, Brellou G.³, Siziopkou C.⁴, Vamvakerou M.², Georgaki V.², Voutsinou A.⁵,
Mastora C.², Papazoglou L.G.²**

¹ Clinic of Surgery, Faculty of Veterinary Medicine, University of Thessaly, Karditsa Greece

² Department of Clinical Sciences, Faculty of Veterinary Medicine, Aristotle University of Thessaloniki, Thessaloniki, Greece

³ Laboratory of Pathology, Faculty of Veterinary Medicine, Aristotle University of Thessaloniki, Thessaloniki, Greece

⁴ Private Practice Thessaloniki, Greece

⁵ MS Scholar Funded by State Scholarships Foundation, Department of Clinical Sciences, Faculty of Veterinary Medicine, Aristotle University of Thessaloniki, Thessaloniki, Greece

Σιελοκήλη στη γάτα. Αναφορά σε 2 περιστατικά

**Τσιώλη Β.¹, Μπρέλλου Γ.³, Σιζιόπκου Χ.⁴, Βαμβακερού Μ.², Γεωργάκη Β.², Βουτσίνου Α.²,
Μάστορα Χ.², Παπάζογλου Λ.Γ.²**

¹ Χειρουργική Κλινική, Τμήμα Κτηνιατρικής, Πανεπιστήμιο Θεσσαλίας, Καρδίτσα

² Τομέας Κλινικών, Τμήμα Κτηνιατρικής, Αριστοτέλειο Πανεπιστήμιο Θεσσαλονίκης, Θεσσαλονίκη

³ Εργαστήριο Παθολογικής Ανατομικής, Τμήμα Κτηνιατρικής, Αριστοτέλειο Πανεπιστήμιο Θεσσαλονίκης, Θεσσαλονίκη

⁴ Ελεύθερη επαγγελματίας, Θεσσαλονίκη

⁵ Μεταπτυχιακή φοιτήτρια Υπότροφος ΙΚΥ, Τομέας Κλινικών, Τμήμα Κτηνιατρικής, Αριστοτέλειο Πανεπιστήμιο Θεσσαλονίκης, Θεσσαλονίκη

ABSTRACT. In the present article the history, physical examination findings, laboratory test results, treatment, follow up and outcome of 2 cats with sialoceles were reported. Both cats were presented with a painless fluctuant cervical swelling. In one cat a ranula was also present. Aspiration of the swellings detected highly viscous fluid and cytology of the aspirates was consistent with the appearance of saliva. A diagnosis of sialocele was made. Both cats were managed by resection of the mandibular and sublingual gland complex through a lateral approach. In case 2 marsupialization of the ranula was also performed. The histopathological examination of the excised tissues in one cat was compatible with chronic inflammation of the mandibular and sublingual gland. The outcome was favorable in both cases and no relapses were detected after a mean follow up time of 13 months.

Keywords: cervical sialocele; cat; ranula.

Corresponding author: Lysimachos G. Papazoglou
Department of Clinical Sciences, School of Veterinary Medicine,
Aristotle University of Thessaloniki,
11 Voutyra street, 54627 Thessaloniki, Greece.
E-mail: makdvm@vet.auth.gr

Αλληλογραφία: Λυσίμαχος Γ. Παπάζογλου
Τομέας Κλινικών, Τμήμα Κτηνιατρικής,
Αριστοτέλειο Πανεπιστήμιο Θεσσαλονίκης,
Βουτυρά 11, 54627 Θεσσαλονίκη

Date of initial submission: 06.04.2014
Date of acceptance: 20.04.2014

ΠΕΡΙΛΗΨΗ. Στην παρούσα μελέτη παρουσιάζεται το ιστορικό, τα κλινικά και εργαστηριακά ευρήματα, η θεραπεία, η μετεγχειρητική παρακολούθηση και η εξέλιξη 2 γατών με σιελοκήλη. Και οι 2 γάτες παρουσίασαν ανώδυνη υπογνάθια διόγκωση, ενώ σε μια από αυτές διαπιστώθηκε και βατράχιο. Έγινε αναρρόφηση των διογκώσεων και βρέθηκε πυκνόρρευστο υγρό που κυτταρολογικά ήταν συμβατό με σιέλο. Και οι 2 γάτες υποβλήθηκαν σε εκτομή του υπογνάθιου και υπογλώσσιου σιελογόνου αδένα και σε μια από αυτές έγινε και μαρσιποποίηση του βατράχιου. Η ιστοπαθολογική εξέταση των σιαλογόνων αδένων από τη μια γάτα ήταν συμβατή με αλλοιώσεις χρόνιας φλεγμονής του υπογλώσσιου αδένα. Και οι 2 γάτες είχαν καλή κλινική εξέλιξη και ήταν κλινικά υγιείς μετά από μέση παρακολούθηση 13 μηνών.

Λέξεις ευρετηρίασης: υπογνάθια σιελοκήλη, γάτα, βατράχιο

INTRODUCTION

Sialoceles are subcutaneous, sublingual or pharyngeal accumulations of saliva that is extravasated through a tear in a salivary duct (Ritter and Stanley, 2012). This salivary collection induces an inflammatory reaction resulting in a localized accumulation of saliva (Ritter and Stanley, 2012). Sialoceles have been rarely reported in cats and only 16 cases have been appeared in the literature (Wallace et al., 1972, Harrison and Garrett, 1975, Harvey, 1977, Feinman, 1990, Speakman et al., 1997, Hawe, 1998, Rahal et al., 2003, Kiefer and Davis, 2007, Rahal et al., 2007, Vallefucio et al., 2011). Sialoceles have been reported 3 times more often in dogs than in cats (Spangler and Culbertson, 1991). All the major salivary glands have been involved in the formation of a sialocele in cats (Wallace et al., 1972, Harrison and Garrett, 1975, Harvey, 1977, Feinman, 1990, Speakman et al., 1997, Hawe, 1998, Rahal et al., 2003, Kiefer and Davis, 2007, Rahal et al., 2007, Vallefucio et al., 2011). Clinical signs depend on the location and the extent of the sialocele (Wallace et al., 1972, Harrison and Garrett, 1975, Harvey, 1977, Feinman, 1990, Speakman et al., 1997, Hawe, 1998, Rahal et al., 2003, Kiefer and Davis, 2007, Rahal et al., 2007, Vallefucio et al., 2011). Definitive treatment of sialoceles consists of surgical excision of the affected salivary glands and/or marsupialization and drainage of the sialocele (Wallace et al., 1972, Feinman, 1990, Speakman et al., 1997, Hawe, 1998, Rahal et al., 2003, Kiefer and Davis, 2007, Rahal et al., 2007, Vallefucio et al., 2011). In the present article we report history, physical examination findings, laboratory test results, treatment, follow up and outcome of 2 cats with sialoceles.

CASE DESCRIPTION

Case 1

An 8-months-old, intact male, British shorthair cat, month-old 3.1 kg was referred with a history of a cervical swelling on the right side of 2 months duration. The cat was kept indoors/outdoors but 2 month duration no history of trauma was recorded. The swelling was initially managed with aspiration, from the referring veterinarian, but the swelling recurred soon after. Physical examination revealed a fluctuant non-painful, submandibular swelling in the right side of the head (Fig 1). Aspiration of the swelling revealed a viscous and golden colored fluid (Figs 2,3). Cytology of the fluid was compatible with a sialocele. No other abnormalities were noted. Cefoxitine was administered intravenously for prophylaxis at anesthetic induction. Under general isoflurane anaesthesia the cat was placed in left lateral recumbency and through a right lateral approach the platysma muscle was incised and the mandibular and sublingual salivary glands were removed (figs 4, 5, 6). Evacuation of the sialocele was achieved from the same incision. Closure of the wound was routinely performed in two layers using 3/0 polyglyconate (Monocryl, Ethicon Inc, J&J) in a simple continuous pattern for subcutaneous closure and a simple interrupted pattern for skin closure with 3/0 polyamide suture material (Ethilon, Ethicon Inc, J&J). The cat received pethidine subcutaneously for the immediate postoperative period and oral meloxicam for 3 days after surgery. Gross examination of the excised gland complex revealed that the polystomatic portion of the sublingual gland was absent. Histopathological examination of the excised mandibular and sublingual glands (Fig 6) revealed

the presence of edema, hyperemia and hemorrhage of the glands. Pseudo cyst remnant-like formations were found in between salivary lobules. The above formations were characterized by the presence of dense fibrous tissue, with increased number of collagen bundles, fibroblasts and inflammatory cell infiltrates consisting mainly of macrophages and lymphocytes (Figs 7,8). The microscopic appearance was compatible with a pseudocyst accompanied by chronic inflammation.

The cat recovered uneventfully and discharged from the hospital the day after surgery. Follow-up that was performed by re-examination and telephone communication with the owner revealed that the cat was healthy 14 months after surgery.

Case 2

An 8-month-old, intact female, domestic shorthair cat, weighing 4 kg was presented with a history of a cervical swelling on the left side, dysphagia and ptyalism of 2 weeks duration. The cat was allowed outdoors but there was no history of trauma. Clinical examination identified a soft, non-painful submandibular swelling on the left cervical area and a fluctuant ipsilateral sublingual swelling, extending from the mandibular symphysis to the molar tooth. Aspiration of both swellings revealed the presence of a blood tinged, tenacious fluid. On cytological examination of the fluid mucus was found consistent with saliva and a diagnosis of sialoceles was made. No further abnormalities were found. The cat received antibiotic prophylaxis as in case 1 at anesthetic induction. Surgical treatment was undertaken, under general isoflurane anaesthesia and the left mandibular and sublingual salivary glands were removed and the ranula was marsupialized. Cervical wound closure was performed in a similar way as in case 1. Marsupialization was achieved using 3/0 polyglyconate suture material in a simple interrupted fashion. No histopathological examination was performed. The cat had an uneventful recovery and received pethidine subcutaneously for the immediate postoperative period and oral meloxicam for 4 days after surgery. Re-examination 12 months after the surgery found the cat to be in a good clinical condition.



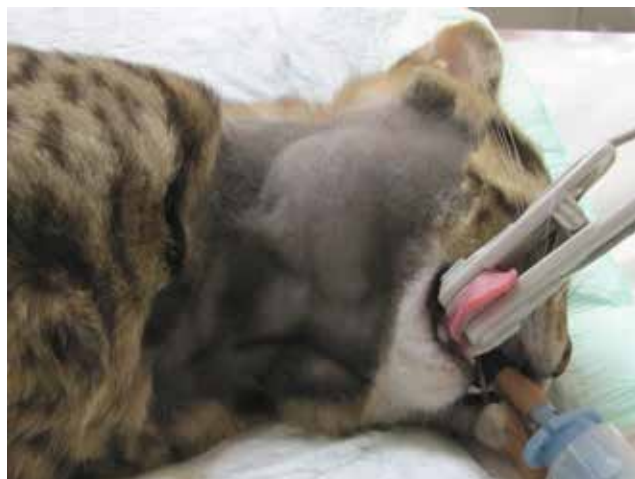

Figure 1. Cervical sialocele in an 8-month-old British shorthair cat.



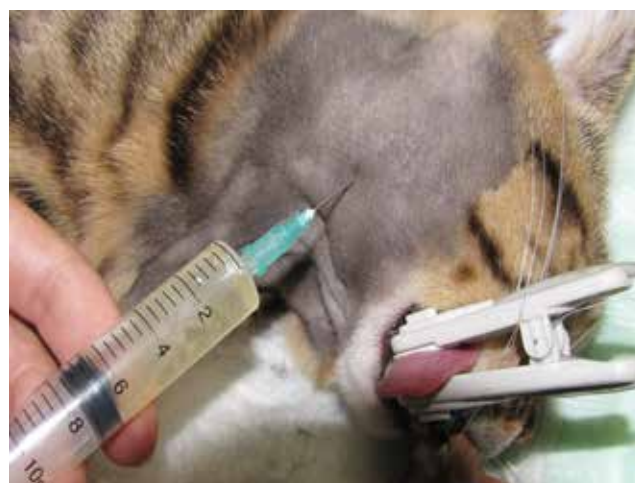

Figure 2. Fine needle aspiration of the sialocele of the cat of fig 1 revealed a golden colored mucoid fluid.



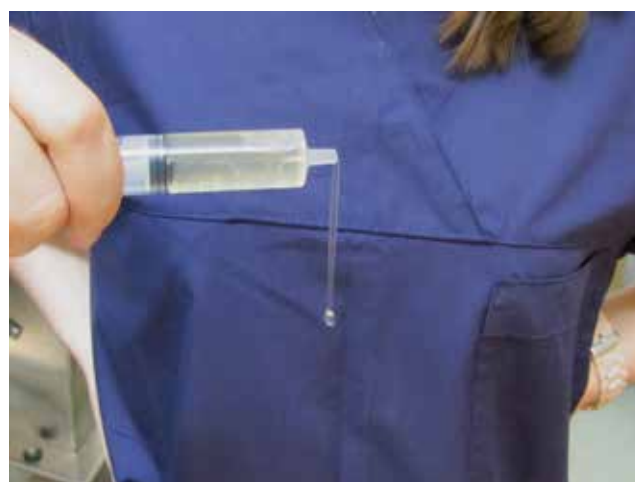

Figure 3. Extrusion of the tenacious fluid from the syringe of the sialocele (cat of fig 1).



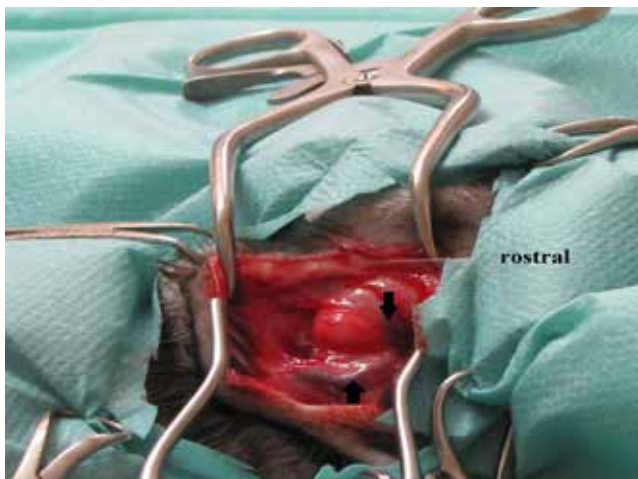

Figure 4. Intraoperative view of the mandibular salivary gland (cat of fig 1). Note that the linguofacial (thicker arrow) and maxillary (small arrow) veins unite over the gland.

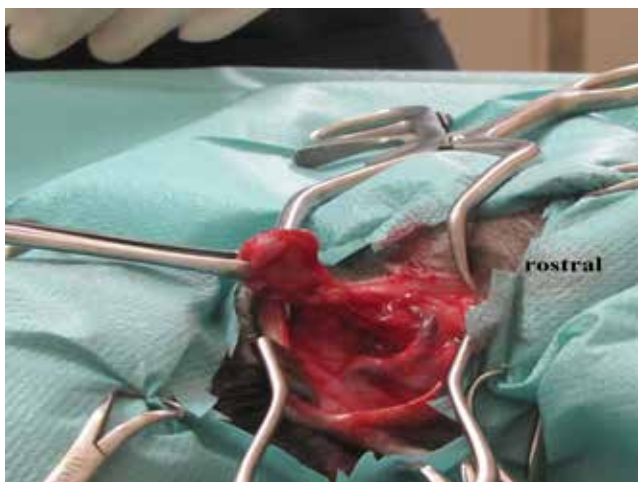

Figure 5. The mandibular and sublingual gland of the cat of fig 1 were dissected free down to the lingual nerve.

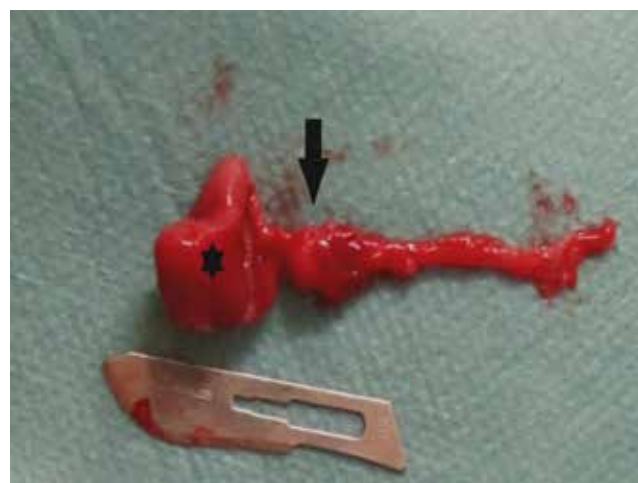

Figure 6. The mandibular (asterisk) and monostomatic sublingual (arrow) gland complex following excision (cat of fig 1). It appears that the polystomatic portion of the sublingual gland is absent.

DISCUSSION

Five major salivary glands are described in cats; the parotid, mandibular, sublingual, zygomatic and molar (Grandage, 1993). The sublingual gland is composed of a monostomatic portion that drains by a single duct and a polystomatic portion that drains by many smaller ducts (Grandage, 1993). The feline sublingual salivary gland is smaller than that of dogs and sometimes the polystomatic portion does not exist in cats as it was shown in one of our cases (Grandage, 1993). The mandibular and sublingual salivary glands open by separate ducts on a small papilla lateral to the frenulum (Kiefer and Davis, 2007). Extravasation of saliva from the rostral polystomatic portion of the sublingual gland leads to a ranula formation, whereas extravasation from the caudal monostomatic portion results in a cervical sialoceles (Glen, 1972). Most of the reported sialoceles in cats have been associated with damage to the sublingual gland (Feinman, 1990, Kiefer and Davis, 2007). In contrast to dogs, where cervical sialoceles are over presented, ranulas are preponderate in cats (Bellenger represented and Simpson, 1992, Kiefer and Davis, 2007). In the study reported here a combination of a cervical sialoceles and a ranula (case 2) is described for the second time in the literature (Feinman, 1990). Possible causes of sialoceles include blunt trauma, bite wounds, surgical or dental procedures in the region, foreign bodies, neoplasia and developmental predisposition (Brown, 1989, Feinman, 1990, Smith, 2010) although in most cases the inciting cause remains unknown. In the cases presented here there was no history of trauma although it cannot be ruled out since both cats had outdoor access. Difficulties in experimentally creating sialoceles indicate that trauma to the glands or obstruction of the ducts not always induces creation of sialoceles (Harrison and Garrett, 1972, Harrison and Garrett, 1975). In the reported cases of sialoceles in cats there is no breed or sex predisposition (Harrison and Garrett, 1975, Feinman, 1990, Speakman et al., 1997, Kiefer and Davis, 2007, Rahal et al., 2007).

Differential diagnosis of cervical swellings in

cats include abscess, neoplasia, foreign body granuloma, branchial cyst, thyroglossal duct cyst, thyroid and parathyroid cyst, pharyngeal remnants and sialoceles (Joffe, 1990, Giles et al., 2007, Kiefer and Davis, 2007, Nelson et al., 2012). In our study a tenacious golden colored or blood tinged fluid was aspirated from the swellings suggesting a sialocele (Kiefer and Davis, 2007). Cytology usually reveals small numbers of neutrophilic leucocytes, lymphocytes, macrophages, and red blood and plasma cells (Ritter and Stanley, 2012). In the present study diagnosis of sialoceles was made based on the history, clinical and cytological examination. Sialocele localization was easily made based on the history and clinical examination findings. Sialography may help in localization but experience in cats is poor.

Treatment of sialoceles includes surgical excision of the affected salivary glands and/or marsupialization and drainage of the sialocele (Wallace et al., 1972, Feinman, 1990, Rahal et al., 2003, Kiefer and Davis, 2007). The mandibular and sublingual salivary complex removal in case 1 combined with marsupialization of the ranula in case 2 proved effective in the present study. Kiefer and Davis (2007) reported that marsupialization alone for the management of ranulas in 2 cats was uncomplicated; however, a larger number of cases are needed to confirm the effectiveness of this treatment option. Histopathological examination of the excised tissue may confirm the presence of salivary glands and may indicate which of the two glands is mainly affected by chronic inflammatory reaction or not (Spreull and Head, 1967, Kiefer and Davis, 2007). In the study presented here it seems that the sublingual gland was responsible for the cervical sialocele and ranula formation in the 2 cats (Kiefer and Davis, 2007).

Recurrence is reported to be the most common complication of surgery for sialoceles in dogs (Tsioli et al., 2013). However, no postoperative complications associated with the surgical management of sialoceles in cats have been published. We believe that by removing the entire mandibular and sublingual salivary gland complex in cats the possibility of

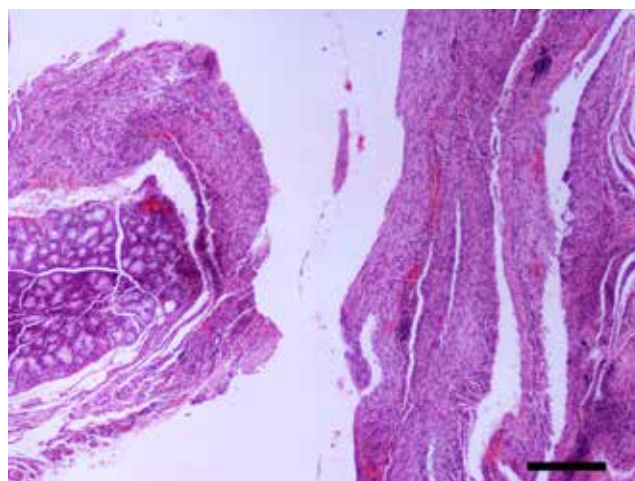

Figure 7. Salivary gland of the cat of fig.1: The gland is associated with a pseudocystic formation that consists of a thick fibrous capsule without epithelial lining. (HE, Bar = 250µm)

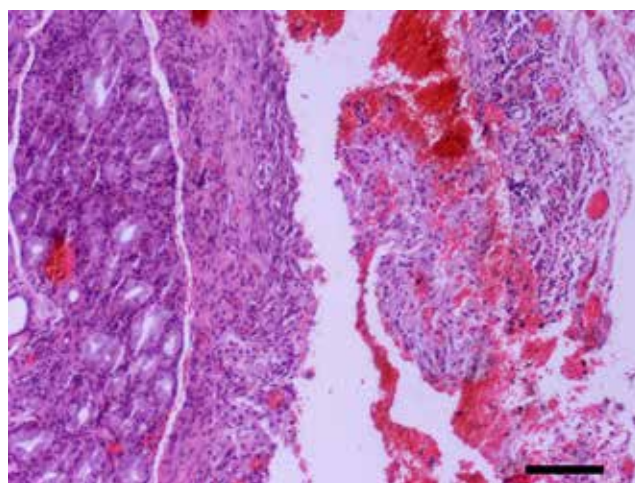

Figure 8. Salivary gland of the cat of fig.1: part of cystic wall bordered by highly vascularized granulation tissue with hyperemia and hemorrhage. Aggregation of lymphocytes and plasma-cytes are prominent within the cyst's wall. (HE, Bar = 100µm)

recurrence is minimal.

In conclusion 2 cats with sialoceles were described. The one cat had a cervical sialocele and the other had a cervical sialocele and a ranula. Excision of the mandibular and sublingual salivary gland complex along with marsupialization of the ranula provided a successful outcome.

Conflict of interest

The authors of the present study declare no conflicting interests. ■

REFERENCES

- Bellenger CR, Simpson DJ (1992) Canine sialoceles-60 clinical cases. *J Small Anim Pract* 33: 376-380.
- Brown NO (1989) Salivary gland diseases. *Probl Vet Med* 1: 281-294.
- Feinman JM (1990) Pharyngeal mucocele and respiratory distress in a cat. *J Am Vet Med Assoc* 197:1179-1180.
- Giles JT, Rochat MC, Snider TA (2007) Surgical management of a thyroglossal duct cyst in a cat. *J Am Vet Med Assoc* 230: 686-689.
- Glen JB (1972) Canine salivary mucoceles: results of sialographic examination and surgical treatment of fifty cases. *J Small Anim Pract* 13: 515-526.
- Grandage G (1993) Functional anatomy of the digestive system. In: (ed: Slatter D) *Textbook of Small Animal Surgery*, 3rd edn. Saunders, Philadelphia, pp. 499-521.
- Harrison J D, Garrett JR (1972) Mucocele formation in cats by glandular duct ligation. *Archs Oral Biol* 17: 1403-1414.
- Harrison, JD, Garrett, JR (1975) An ultrastructural and histochemical study of a naturally occurring salivary mucocele in a cat. *J Comp Path* 85: 411-416.
- Harvey CE (1977) Parotid salivary duct rupture and fistula in the dog and cat. *J Small Anim Pract* 18: 163-168.
- Hawe RS (1998) Parotid salivary sialocele in a cat. *Feline Pract* 26: 6-8.
- Joffe, DJ (1990) Branchial cyst in a cat. *Can Vet J* 31:525-526.
- Kiefer KM, Davis GJ (2007) Salivary mucoceles in cats: a retrospective study of seven cases. *Vet Med* 102: 582-585.
- Nelson LL, Coelho JC, Mietelka K, Langohr IM (2012) Pharyngeal pouch and cleft remnants in the dog and cat: a case series and review. *J Am Anim Hosp Assoc* 48: 105-112.
- Rahal SC, Nunes ALV, Teixeira CR, Cruz ML (2003) Salivary mucocele in a wild cat. *Can Vet J* 44: 933-934.
- Rahal SC, Mamprim MJ, Caporali EH, Ciani RB (2007) Temporomandibular joint ankylosis and salivary mucocele in a cat: case report. *Arq Bras Med Vet Zootec* 59:140-144.
- Ritter MJ, Stanley BJ (2012) Salivary glands. In: (eds: Tobias K M, Johnston SA) *Veterinary Surgery: Small Animal*. Saunders, St Louis, pp.1439-1447.
- Smith MM (2010) Surgery for cervical, sublingual and pharyngeal mucocele. *J Vet Dent* 27: 268-273.
- Spangler WL, Culbertson MR (1991) Salivary gland disease in dogs and cats: 245 cases (1985-1988). *J Am Vet Med Assoc* 198: 465-469.
- Speakman AJ, Baines S J, Williams JM, Kelly DF (1997) Zygomatic salivary cyst with mucocele formation in a cat. *J Small Anim Pract* 38: 468-470.
- Spreul JSA, Head KW (1967) Cervical salivary cysts in the dog. *J Small Anim Pract* 8: 17-35.
- Tsioli V, Papazoglou LG, Basdani E, Kosmas P, Brellou G, Poutahidis T, Bagias S (2013) Surgical management of recurrent cervical sialoceles in four dogs. *J Small Anim Pract* 54: 331-333.
- Vallefuoco R, Jardel N, Mrini ME, Stambouli F, Cordonnier N (2011) Parotid salivary duct sialocele associated with glandular duct stenosis in a cat. *J Feline Med Surg* 13:781-783.
- Wallace LJ, Guffy MM, Gray AP, Glifford JH (1972) Anterior cervical sialocele (salivary cyst) in a domestic cat. *J Am Anim Hosp Assoc* 8: 74-78.